Journal of Advances in Medicine and Medical Research



27(2): 1-10, 2018; Article no.JAMMR.41815 ISSN: 2456-8899 (Past name: British Journal of Medicine and Medical Research, Past ISSN: 2231-0614, NLM ID: 101570965)

The Expression of Human Epididymis Protein 4a (HE4) in the Normal Gastric Epithelia and Its Role in the Development of Intestinal Metaplasia and Gastric Cancer

Betul Celik^{1*}, Tangul Bulut¹ and ArzuDidem Yalcin²

¹Department of Pathology, SB University Antalya Hospital, Antalya, Turkey. ²Department of Allergy and Immunology, SB University Antalya Hospital, Antalya, Turkey.

Authors' contributions

This work was carried out in collaboration between all authors. Author BC designed the study, managed the literature searches, wrote the protocol and wrote the first draft of the manuscript. Authors TB and BC performed the statistical analysis. Authors BC, TB and ADY managed the analyses of the study. All authors read and approved the final manuscript.

Article Information

DOI: 10.9734/JAMMR/2018/41815 <u>Editor(s):</u> (1) Dr. Rui Yu, Environmental Sciences & Engineering, Gillings School of Global Public Health, The University of North Carolina at Chapel Hill, USA. <u>Reviewers:</u> (1) Akila Prashant, JSS Academy of Higher Education & Research, India. (2) Anwar Tawfik Amin, Assiut University, Egypt. (3) Naoki Hashimoto, Kindai University, Japan. Complete Peer review History: <u>http://www.sciencedomain.org/review-history/25556</u>

Original Research Article

Received 26th April 2018 Accepted 4th July 2018 Published 14th July 2018

ABSTRACT

Background: Biomarkers that allow early diagnosis of gastric carcinoma (GC) patients are limited. Human epididymal protein 4 (HE4) is a novel biomarker for epithelial ovarian and lung cancer. This study was designed to evaluate the role of HE4 in the development of intestinal metaplasia (IM) and gastric carcinoma.

Methods: A total of 41 patients with a diagnosis of GC and 48 patients with a diagnosis of IM were enrolled. Gastric cancer samples were taken from patients who underwent gastric resection due to GC. For IM, biopsies obtained from patients who underwent endoscopic examination for non-tumoral reasons were used. Intestinal metaplasia adjacent to GC was also examined separately. For HE4 expression, immunohistochemistry was used and the results were compared to

^{*}Corresponding author: E-mail: bet_celik@yahoo.com;

demographic, clinic, pathologic and prognostic parameters.

Results: The patients were 38–90 years-old (mean: 65.6). Tumor localization were antrum in 37.8%, corpus in 27%, lesser curvature in 21.6%, greater curvature in 5.4%, and cardia in 8.1% of patients. Tumor sizes ranged between1-13 cm (mean 5.54). There were 37.8% well to moderately, and 62.2% poorly differentiated carcinoma. Pathological T evaluations were as follows: pT1=13.5%; pT2=8.1%; pT3=59.4%; pT4=18.9% patients. The expression of HE4 was seen in 50% of tumors. Among the tumor samples that harbor intestinal metaplasia, HE4 expression in metaplastic cells was seen in 61.1% of the cases. Diffuse type carcinoma had more HE4 expression than intestinal type cancers and there was an inverse correlation between depth of tumor invasion and the presence of HE4 (p=0.037).

Conclusions: Human epididymal protein 4 was expressed in normal oxyntic glands and metaplastic cells as well as GC cells but not in the surface foveolar epithelium. It was expressed mostly in diffuse type carcinoma. HE4 may be involved in personalized treatment in gastric cancer.

Keywords: HE4; stomach; carcinoma; intestinal metaplasia.

1. INTRODUCTION

The role of histological parameters ie; atrophic gastritis, intestinal metaplasia (IM) and dysplasia in the development of gastric cancer is indisputable. Of these triple precursor lesion called Correa cascade, IM has a progression rate of 0.377% [1,2]. The development of intestinal metaplasia is actually a protective response to inflammation, but it increases the risk of neoplastic transformation as well [3,4]. The prevalence of intestinal metaplasia is high in countries where H. pylori infection and stomach cancer are common. As a consequence of this observation, IM is thought to be the result of a number of genetic events that are mostly caused by H. pylori infection, but the molecular mechanisms that transform normal epithelia to intestinal metaplasia is yet to be elucidated.

Although carcinoembryonic antigen (CEA) and cancer antigen 19-9 (CA19-9) have been used for gastric cancer diagnosis, ubiquitous biomarkers are rare and despite the treatment with oxaliplatin, cisplatin and paclitaxel, the majority of patients relapse following chemotherapy, and therefore, there is a need for tailored treatment strategies.

Human epididymal protein 4 (HE4) belongs to whey protein family that contains acidic 4disulfide center [5,6]. It was discovered in the epididymis but has been shown to be overexpressed in ovarian and lung cancers as well [7,8]. When ovarian cancer cell cDNA is hybridized and then compared to the sequences in the community, the HE4 gene is found to be present [9]. For ovarian cancer screening, HE4 has been registered as the equivalent of CA125: When the serum cut-off value is kept at70 pmol/L, HE4 level is found to be statistically higher in patients with ovarian cancer compared to patients with benign gynecological diseases [10]. The value of HE4 in ovarian cancer diagnosis is higher than that of CA125 in logistic regression analyzes [11].

In this study, we investigated the expression of HE4 in normal gastric epithelia, the cells of intestinal metaplasia and gastric carcinoma in order to elucidate the role of, if any, HE4 in the development of IM and gastric carcinogenesis. We also compared our findings with histological parameters and H. pylori presence.

2. MATERIALS AND METHODS

After obtaining approval from Antalya Education and Research Hospital Ethics Committee (#12/27, 30/06/2016), 48 gastric endoscopic antral biopsy that had IM graded as 3 positive (intense) (Group I) and one representative tumor block containing sufficient tumor tissue from 41 gastric adenocarcinoma patients (Group II) were chosen retrospectively. Exclusion criteria were tumors with <10 tumor cells, tumors from metastatic focuses and endoscopic biopsies without full thickness gastric biopsies.

Patient information and histopathological parameters of each patient were obtained from the relevant pathology reports and from the hospital data basis. For tumor pathology reports, the AJCC cancer staging system, 7th Ed and for endoscopic biopsy reports, Sydney System was used [12]. Immunohistochemical study was performed on paraffin embedded tissues that were fixed in formalin. HE4 immunostaining was applied manually. Tissue sections of normal human epididymis processed in a comparable manner provided as positive control. Negative controls were obtained by omitting the primary antibody. Cytoplasmic staining was graded for intensity (0, negative; 1, weak; 2, moderate; and 3, strong) and percentage of positive cells [0 (0%), 1 (1–24%), 2 (25–49%) and 3 (50–100%)]. Protein expression was then defined as negative, weak (score 1–2), moderate (score 3–4) or strong (score \geq 5).

2.1 Immunohistochemical Procedure

Formalin-fixed, paraffin-embedded sections were de-waxed with xylene and rehydrated through gradient ethanol into phosphate-buffered solution (PBS). Endogenous peroxidase activity was quenched with 0.3% H2O2 in methanol for 10 minutes at room temperature. Tris-EDTA buffer (ab93684; Abcam, Cambridge, MA, USA) was used for antigen retrieval in a domestic microwave. Protein block was applied for 5 minutes before application of the rabbit polyclonal antibody to HE4 [anti-HE4 antibody (EPR16658) (ab200828), 1:2,000 dilution]. After 2 h incubation with the primary antibody, biotinylated goat anti rabbit IgG secondary antibody and Streptavidin Peroxidase were applied. Diaminobenzidine (DAB) was used as chromogen. Slides washed in PBS three times and lightly counterstained with hematoxylin, followed by dehydration and coverslip mounting.

2.2 Statistical Analysis

All data were evaluated by using SPSS for Windows ver. 11.5 (Chicago, INC.). We used Chi-Square test and Fisher-Exact test to compare groups for categorical data. Unpaired t test (if variable has normal distribution) and Mann-Whitney U test (if variable has abnormal distribution) for continuous variables.

Frequencies and percentages were given as descriptive statistics for categorical data. Mean \pm SD (Median) were given for continuous data. P values < 0.05 were considered to be significant in all tests.

3. RESULTS

One case which was HE4 negative was neuroendocrine carcinoma and was excluded from the study. One cancer slide had no enough tumor cells but had IM. This case was included in Group I. During IHC staining, 3 samples from cancer slides and 7 samples from IM slides were washed off while antigen retrieval heating. There were not enough metaplastic cells (grades less than 1) in six cases. In total, 37 patients with a diagnosis of adenocarcinoma and 34 patients with a diagnosis of IM were eligible for the study. There were 14 female and 23 male patients, aged 38-90 years (mean: 65.6) in Group II. Tumor localization were antrum in 14 (37.8%), corpus in 10 (27%), lesser curvature in 8 (21.6%), greater curvature in 2 (5.4%), and cardia in 3 (8.1%) patients and tumor sizes ranged between 1-13 cm (mean 5.54). There were 3 (8.1%) well, 11 (29.7%) moderately, 13 (35.1%) poorly differentiated tumor and 10 (27%) signet cell carcinoma. Pathological T and N evaluations were as follows: pT1=5 (13.5%); pT2=3 (8.1%); pT3=22 (59.4%); pT4=7 (18.9%) patients and pN0=10 (27%); pN1=5 (13.5%); pN2=7 (18.9%); pN3=15 (40.5%) patients (Table1). The expression of HE4 was seen in 18 (50%) tumors in which there were four 1+ (11.1%); nine 2+ (25%); and five 3+ (13.9%) staining (Fig. 1 and 2). Interestingly, one endoscopic biopsy that harbored dysplastic epithelia which expressed HE4 protein (Fig. 3).

Of the 34 endoscopic biopsies in which metaplastic cells successfully stained with HE4, there were six 1+ (17.6%); nine 2+ (26.5%) and eleven 3+ (32.4%) staining (Fig. 4). Overall HE4 expression was 76.5%, whereas 8 cases (23.5%) were negative with HE4 (Table 2). Pretty much the same HE4 expression rate in metaplastic cells in the vicinity of thetumorwas seen: Eleven out of 18 cases (61.1%) (Table 3). Besides metaplastic cells, we observed that while superficial foveolar tall columnar mucous epithelium almost never expressed HE4 protein, the long tubular gastric glands usually expressed HE4 protein (Fig. 5).

Regarding inflammatory activity and H. Pylori status, all but one of the biopsies had chronic (97%) and 26 (76.5%) had active inflammation. Helicobacter pylori were seen in the 18 (53%) of the biopsy. Level of tumor invasion was inversely correlated with the HE4 expression (p=0.037) but there was no statistical relationships between the presence of HE4 and age (p=0.56), gender (p=0.3), tumor location (p=0.86), tumor size (p=0.83), tumor grade (p=0.34), nodal status (0.083), chronicity (p=0.76), activity (p=0.6), and the presence of H. pylori (p =0.58). The data of our cases were given collectively in Table1.

HE4 expression						
			Present, n (%)	Absent, n (%)	р	
Age	(Mean±SD)		64,17±16,58	67,17±17,78	0.559	
Gender	male	#23	13 (56,5)	10 (43,5)	0.298	
	female	#13*	5 (38,5)	8 (61,5)		
Tumor location	antrum	#14*	6 (46,2)	7 (53,8)	0.860	
	corpus	#10	4 (40)	6 (60)		
	lesser curvature	#8	5 (62,5)	3 (37,5)		
	greater curvature	#2	1 (50)	1 (50)		
	cardia	#3	2 (66.7)	1 (33.3)		
Tumor size	(Mean±SD)		5,14±2,35(5,50)	6,07±3,66(5,00)	0,830	
Tumor grade	well	#3	2 (66.7)	1 (33.3)	0.34	
-	moderately	#11	5 (45,5)	6 (54,5)		
	poor	#13*	4 (33,3)	8 (72,7)		
	signet	#10	7 (70)	3 (30)		
рТ	1	#5*	4 (100)	0 (0)	0.037	
•	2	#3	0 (0)	3 (100)		
	3	#22	12 (54,5)	10 (45,5)		
	4	#7	2 (28,6)	5 (71,4)		
рN	0	#10	7 (70)	3 (30)	0.083	
	1	#5	0 (0)	5 (100)		
	2	#7*	3 (50)	3 (50)		
	3	#15	8 (53,3)	7 (46,7)		

Tablo 1. Clinicopathological characteristics and the expression of Human Epididymis Protein-4 in Group II (gastric cancer patients)

*1 patient had less tumor cells but HE4 was positive in metaplastic cells

Table 2. Human Epididymis Protein-4 expression in the metaplastic cells obtained from endoscopic biopsies

HE4 expression								
			Present, n (%)	Abse	nt, n (%)	р		
Chronicity	yes	#33	25 (75,8)	8	(24,2)	0.765		
	no	#1	1(100)	0	(0)			
Activity	yes	#26	19 (73,1)	7	(26.9)	0.615		
	no	#5	4(80)	1	(20)			
H. pylori	yes	#18	14 (77.8)	4	(22,2)	0.583		
	no	#16	12 (75)	4	(25)			

Table 3. Human Epididymis Protein-4 expression in the metaplastic cells in the vicinity of the
tumor

HE4 expression in metaplastic cells						
		Present	Absent	р		
		n (%)	n (%)			
Tumor location	antrum #11	6 (54,5)	5 (45,5)	0.478		
	corpus #5	3 (60)	2 (40)			
	cardia #2	2 (100)	0 (0)			

4. DISCUSSION

Human epididymis 4 (HE4) protein is a secretory protease inhibitor [13] and involves in the innate immunity of the respiratory tract and nasal cavity [6].It was originally discovered in the epididymis but is now shown to over-expressed in different types of carcinoma: Silencing of HE4 in ovarian cancer cells results in the inhibition of proliferation and the decrease of invasion [14,15]. On the other hand, over-expression of HE4 results greater adhesion and migration of Çelik et al.; JAMMR, 27(2): 1-10, 2018; Article no.JAMMR.41815

cancer cells. Besides these in-vitro studies, in vivo studies also demonstrated that serum level of HE4 increases in ovarian cancer patients and this increase is associated with worse progression-free survival (PFS), and it is an independent prognostic parameter for PFS [16]. Besides ovarian carcinoma patients, HE4 is also detected in the serum or pleural effusion of patients with lung cancer and its utility for lung cancer diagnosis has been investigated in different studies [17-19].

There are few studies conducting on gastric cancer: Gastrin-deficient mice have a little HE4 expression in the normal gastric mucosa [20]. Silencing of HE4 expression in gastric cancer cells leads to increased apoptosis and decreased proliferation [21].

Two types of gastric metaplasia develop in the human stomach and considered putative preneoplastic lesions: Goblet cell intestinal metaplasia and pseudopyloric metaplasia [22]. In intestinal metaplasia, the metaplasticepithelium

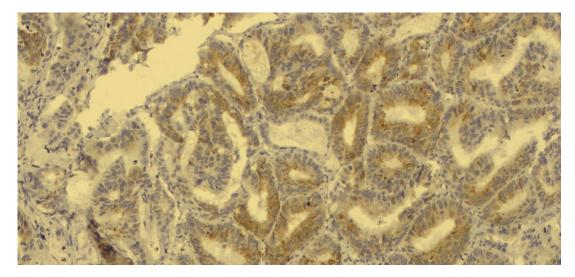

Fig. 1. Strong and diffuse Human Epididymis Protein-4 expression in seen in this moderately differentiated adenocarcinoma cases (anti-HE4, x10)

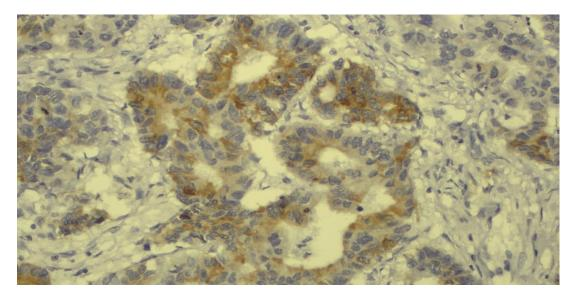

Fig. 2. Closer view highlights luminal as well as cytoplasmic staining in tumor cells (anti-HE4, x20)

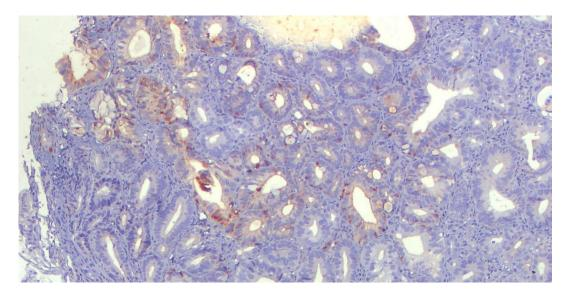

Fig. 3. Back to back glands with crowded nuclei are the hallmark of this displastic focus. Note HE4 expression in pre-neoplastic cells (anti-HE4, x10)

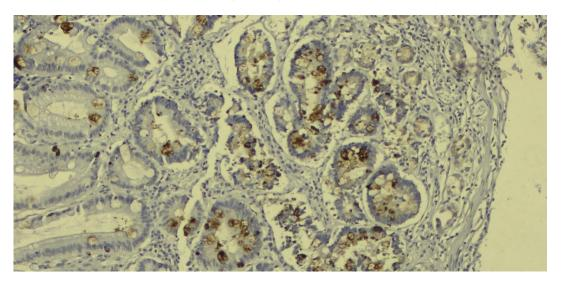

Fig. 4. Metaplastic cells in the form of Goblet cells in the foveolar epithelium. Deep gastric glands have strong HE4 expression (anti-HE4, x10)

is seen morphologically as goblet cells and absorptive enterocytes and according to enzyme histochemistry, sulfomucin-containing type is associated with increased risk of gastric cancer [23]. Pseudopyloric metaplasia, also called fundicantralisation or spasmolytic polypeptide expressing metaplasia (SPEM), on the other hand, is characterized by the antral type metaplastic transformation of the oxyntic mucosa. Contrary to true pyloric glands present in the antrum, these cells does not produce gastrin (hence the name pseudopyloric) but expresses spasmolytic polypeptide [24]. Our study localized HE4 in the oxyntic mucosa. To our knowledge, localization of HE4 in the oxyntic mucosa has never been observed before. Nozaki et al. indicate that HE4 is not detected in the normal human fundic (oxyntic) mucosa but it is positive in all metaplastic lesions, including metaplasia pseudopyloric and intestinal metaplasia [25]. Our study also confirmed its presence in the metaplastic cells but contrary to their observation, we detected diffuse and strong HE4 expression in oxyntic mucosa (Fig. 5). Even IM cells present in the cardiac mucosa expressed HE4. HE4 was absent on the surface

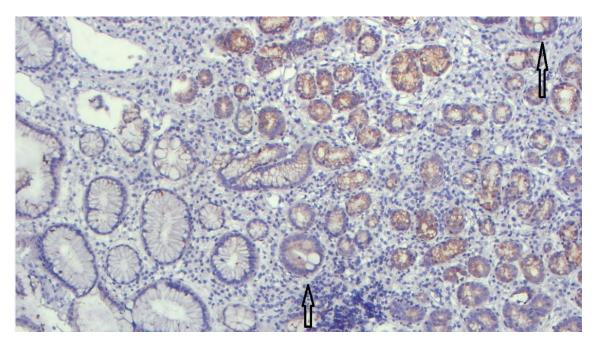

Fig. 5. Superficial foveolar epithelium is devoid of HE4 expression, while the long tubular gastric glands have diffuse and strong expression. Some metaplastic cells also have weak expression (arrow) (anti-HE4, x10)

epithelium. It's presence in metaplastic cells as seen in our study is consistent with the proposal that the origin of metaplastic cells are the HE4 positive stem cells located in the base of the gland instead of surface foveolar cells [26-29]. There is a need to sub-classify gastric cancers into types in which it originates: Foveolar, oxyntic, fundic, etc [30].

The HE4 expression diffuse-type in adenocarcinoma has been higher than intestinal type adenocarcinoma in a study (61% vs 25%) [31].Although not statistically significant, higher HE4 expression in diffuse-type adenocarcinoma than intestinal type adenocarcinoma was also observed in our study (70% vs 41%). We also observed that HE4 expression was inversely correlated with invasiveness and it has been statistically significant (p< 0.05). Oppositeresults were seen in studies conducted on ovarian, endometrial and lung cancers: Serum HE4 level had been correlated with myometrial invasion [32,33], treatment response of ovarian cancer [34]and lung cancer [35]. As a secreted protein, higher tumor volume would lead higher serum level of HE4, as tumor cells produce and secrete HE4. Higher serum level of HE4 in these tumors actually reflects higher tumor volume. If normal oxyntic mucosa possesses this protein, as observed in our study, higher tumor size would

have had higher HE4 expression. This hypothesis was not proved in our study but the study of Guo et al has proven the hypothesis: HE4 was significantly correlated with Lauren classification, TNM stage, and tumor size [36].The opposite observation seen in our study, ie: inverse correlation with the depth of tumor invasion may be due to a number of cases present in T1tumors in our study group.

The cell-growth-related signals are AKT and ERK. Knockdown of HE4 in ovarian cancer cells result in the reduction in cell growth and increased sensitivity to cisplatin[37] and HE4-overexpressing ovarian clones display increased resistance to cisplatin and paclitaxel [38]. The same result was observed in gastric carcinoma cells: Silencing of HE4 inhibits activation of AKT and ERK1/2 [36]. These are in vivo studies but it is obvious that HE4 involves in intestinal metaplasia, gastric carcinogenesis, biological behavior and treatment response. In vivo studies are needed to clarify this issue.

Our study has limitation. Besides small study population, we didn't investigate HE4 expression in the cell of SPEM, a novel candidate for gastric cancer development that gives rise to IM [39,40]. We also didn't test serum level of HE4 due to retrospective nature of the study.

5. CONCLUSION

In conclusion, HE4 is expressed in oxyntic mucosa and the cells in intestinal metaplasia. It is expressed in diffuse type carcinoma compared to intestinal-type carcinoma. Before making a conclusion regarding expression correlation with pT1, large scale studies are needed. HE4 may be good a candidate for personalized treatment.

CONSENT

As per international standard or university standard written participant consent has been collected and preserved by the authors.

ETHICAL APPROVAL

As per international standard or university standard, written approval of Ethics committee has been collected and preserved by the authors.

ACKNOWLEDGEMENTS

This work was funded by Educational Commission at Antalya Training Hospital. We thank MertCesur and Onur Ergun for their prompt help obtaining archival formalin-fixed, paraffinembedded tissues and SerpilYigit and Yusuf Kaymakci for their technical assistance.

COMPETING INTERESTS

Authors have declared that no competing interests exist.

REFERENCES

- Correa P, Piazuelo MB. The gastric precancerous cascade. J Dig Dis. 2012; 13(1):2-9. DOI: 10.1111/j.1751-2980.2011.00550.x.
- González CA, Pardo ML, Ruiz Liso JM, et al. Gastric cancer occurrence in preneoplastic lesions: A long- term followup in a high-risk area in Spain. Int J Cancer. 2010;127(11):2654–60.
- Mesquita P, Raquel A, Nuno L, et al. Metaplasia—a trans differentiation process that facilitates cancer development: the model of gastric intestinal metaplasia. Crit Rev Oncog. 2006;12(1–2):3–26. PMID:17078204
- Pittayanon R, Rerknimitr R, Klaikaew N, et al. The risk of gastric cancer in patientswith gastric intestinal metaplasia in

5-year follow-up. Aliment Pharmacol Ther. 2017.

DOI: 10.1111/apt.14082

- Ma Q, Wang Q, Zhong D. Advances of human epididymis protein 4 in lung cancer. Zhongguo Fei Ai Za Zhi. 2015;18(3):184-6.
- Bingle L, Cross SS, High AS. WFDC2 (HE4): A potential role in the innate immunity of the oral cavity and respiratory tract and the development of adenocarcinomas of the lung. Respir Res. 2006;6;7:61.
- Bulut T, Celik B, Yalcin AD, Keser S: Tissue expression of HE4 and its correlation with CA125 and p53 in high grade serous ovarian carcinoma. Eur J Gyneacol Oncol. 2017;38(5):745-749.

DOI: 10.12892/ejgo3992.2017.

- Choi SI, Jang MA, Jeon BR, Shin HB, Lee YK, Lee YW. Clinical Usefulness of Human Epididymis Protein 4 in Lung Cancer. Ann Lab Med. 2017;37(6):526-530. DOI: 10.3343/alm.2017.37.6.526.
- Schummer M, Ng WV, Bumgarner RE. Comparative hybridization of an array of 21,500 ovarian cDNAs for the discovery of genes overexpressed in ovarian carcinomas. Gene. 1999;238(2):375-85.
- Dikmen ZG, Colak A, Dogan P, Tuncer S, Akbiyik F. Diagnostic performances of CA125, HE4, and ROMA index in ovarian cancer. Eur. J. GynaecolOncol. 2015; 36(4):457-62.
- 11. Macuks R, Baidekalna I, Donina S. An ovarian cancer malignancy risk index composed of HE4, CA125, ultrasonographic score, and menopausal status: use in differentiation of ovarian cancers and benign lesions. Tumour Biol. 2012;33(5):1811-7.
- Price AB. The Sydney system: Histological division. J Gastroenterol Hepatol 1991;6: 209-22.
- Kirchhoff C, Habben I, Ivell R, Krull N. A major human epididymis-specific cDNA encodes a protein with sequence homology to extracellular proteinase inhibitors. Biol Reprod. 1991;45(2):350-7.
- Zhu YF, Gao GL, Tang SB, Zhang ZD, Huang QS. Effect of WFDC 2 silencing on the proliferation, motility and invasion of human serous ovarian cancer cells in vitro. Asian Pac J Trop Med. 2013;6(4):265-72.
- Lu R, Sun X, Xiao R, Zhou L, Gao X, Guo L. Human epididymis protein 4 (HE4) plays a key role in ovarian cancer cell

adhesion and motility. Biochem Biophys Res Commun. 2012;419(2):274-80. DOI: 10.1016/j.bbrc.2012.02.008

 Steffensen KD, Waldstrøm M, Brandslund I, Jakobsen A. Prognostic impact of prechemotherapy serum levels of HER2, CA125, and HE4 in ovarian cancer patients. Int J Gynecol Cancer. 2011; 21(6):1040-7.

DOI: 10.1097/IGC.0b013e31821e052e

- 17. Zeng Q, Liu M, Zhou N, Liu L, Song X. Serum human epididymis protein 4 may be a better tumor marker in early lung cancer. Clin Chim Acta. 2016;455:102-6.
- Liu W, Yang J, Chi PD, Zheng X, Dai SQ, Chen H, Xu BL, Liu WL. Evaluating the clinical significance of serum HE4 levels in lung cancer and pulmonary tuberculosis. Int J Tuberc Lung Dis. 2013;17(10):1346-53. DOI: 10.5588/ijtld.13.0058
- Celik B, Bulut T. Human epididymis protein 4 may not be a reliable screening biomarker for detecting lung carcinoma patients. Biomed Rep. 2017;7(4):297-300. DOI: 10.3892/br.2017.971
- 20. Goldenring JR, Nam KT. Prog Mol Biol Transl Sci. Oxyntic Atrophy, Metaplasia, and Gastric Cancer. 2010;96:117-31. DOI: 10.1016/B978-0-12-381280-3.00005-1
- 21. Guo YD, Wang JH, Lu H, et al. The human epididymis protein 4 acts as a prognostic factor and promotes progression of gastric cancer. Tumour Biol. 2015;36(4):2457-64. DOI: 10.1007/s13277-014- 2858-0
- 22. Schmidt PH, Lee JR, Joshi V. Identification of a metaplastic cell lineage associated with human gastric adenocarcinoma. Lab. Invest 1999;79:639–646.
- González CA,Sanz-Anquela JM, Companioni O, et al. Incomplete type of intestinal metaplasia has the highest risk to progress to gastric cancer: Results of the Spanish follow-up multicenter study. J Gastroenterol Hepatol. 2016;31(5):953-8.
- 24. Rubio CA. My approach to reporting a gastric biopsy. J Clin Pathol. 2007; 60(2):160-6.
- 25. Nozaki K, Ogawa M, Williams JA. A molecular signature of gastric metaplasia arising in response to acute parietal cell loss. Gastroenterol. 2008;134(2):511-22.
- 26. Gutierrez-Gonzalez L, Graham TA, Rodriguez-Justo M, et al. The clonal origins of dysplasia from intestinal metaplasia in the human stomach.

Gastroenterology. 2011;140:1251–1260. DOI: 10.1053/j.gastro.2010.12.051

- Hayakawa Y, Fox JG, Wang TC. Isthmus stem cells are the origins of metaplasia in the gastric corpus. Cell. Mol. Gastroenterol. Hepatol. 2017;4:89–94. DOI: 10.1016/j.jcmgh.2017.02.009
- 28. Hayakawa Y, Wang TC. Isthmus progenitors, not chief cells, are the likely origin of metaplasia in eR1– CreERT; LSL-Kras^{G12D} mice. Gastroenterology. 2017; 152:2078–2079.

DOI: 10.1053/j.gastro.2017.02.043

 Hayakawa Y, Fox JG, Wang TC. The origins of gastric cancer from gastric stem cells: Lessons from mouse models. Cell. Mol. Gastroenterol. Hepatol. 2017;3:331– 338.

DOI: 10.1016/j.jcmgh.2017.01.013.).

- Benedict MA, Lauwers GY, Jain D: Gastric Adenocarcinoma of the Fundic Gland Type: Update and Literature Review. J ClinPathol. 2018;149(6):461-473. DOI: 10.1093/ajcp/agy019
- 31. O'Neal RL, Nam KT, LaFleur BJ, et al. Human epididymis protein 4 is upregulated in gastric and pancreatic adenocarcinomas. Hum Pathol. 2013; 44(5):734-42.

Doi: 10.1016/j.humpath.2012.07.017.

 Dewan R, Dewan A, Hare S, Bhardwaj M, Mehrotra K. Diagnostic performance of serum human epididymis protein 4 in endometrial carcinoma: A pilot study. J Clin Diagn Res. 2017;11(7):XC01-XC05.

DOI: 10.7860/JCDR/2017/28926.10285

- Presl J, Ovesna P, Novotny Z, et al. importance of preoperative knowledge of the biomarker HE4 in early-stage endometrial cancer regarding surgical management. Anticancer Res. 2017; 37(5):2697-2702.
- Chudecka-Głaz A, Cymbaluk-Płoska A, Wężowska M, Menkiszak J: Could HE4 level measurements during first-line chemotherapy predict response to treatment among ovarian cancer patients? PLoS One. 2018;13(3): e0194270.
- 35. Choi SI, Jang MA, Jeon BR, Shin HB, Lee YK, Lee YW: Clinical Usefulness of Human Epididymis Protein 4 in Lung Cancer. Ann Lab Med. 2017;37(6):526-530.
- Guo YD, Wang JH, Lu H, et al. The human epididymis protein 4 acts as a prognostic factor and promotes progression of gastric

cancer. Tumour Biol. 2015;36(4):2457-64. DOI: 10.1007/s13277-014-2858-0

- Lee S, Choi S, Lee Y, Chung D, Hong S, Park N: Role of human epididymis protein 4 in chemoresistance and prognosis of epithelial ovarian cancer. J Obstet Gynaecol Res. 2017;43(1):220-227.
- DOI: 10.1111/jog.13181
 38. Ribeiro JR, Schorl C, Yano N, et al. HE4 promotes collateral resistance to cisplatin and paclitaxel in ovarian cancer cells. J Ovarian Res. 2016;9(1):28.
- Goldenring JR, Nam KT, Wang TC, Mills JC, Wright NA. SPEM and IM: Time for reevaluation of metaplasias and the origins of gastric cancer. Gastroenterology. 2010; 138(7):2207-2210.e1. DOI: 10.1053/j.gastro.2010.04.023
- Hoffmann W. Current status on stem cells and cancers of the gastric epithelium. Cebrià F, ed. International Journal of Molecular Sciences. 2015;16(8):19153-19169. Gastroenterology. 2008;134(2): 511-22.

DOI: 10.3390/ijms160819153

© 2018 Çelik et al.; This is an Open Access article distributed under the terms of the Creative Commons Attribution License (http://creativecommons.org/licenses/by/4.0), which permits unrestricted use, distribution, and reproduction in any medium, provided the original work is properly cited.

Peer-review history: The peer review history for this paper can be accessed here: http://www.sciencedomain.org/review-history/25556